# Wirbelsäule



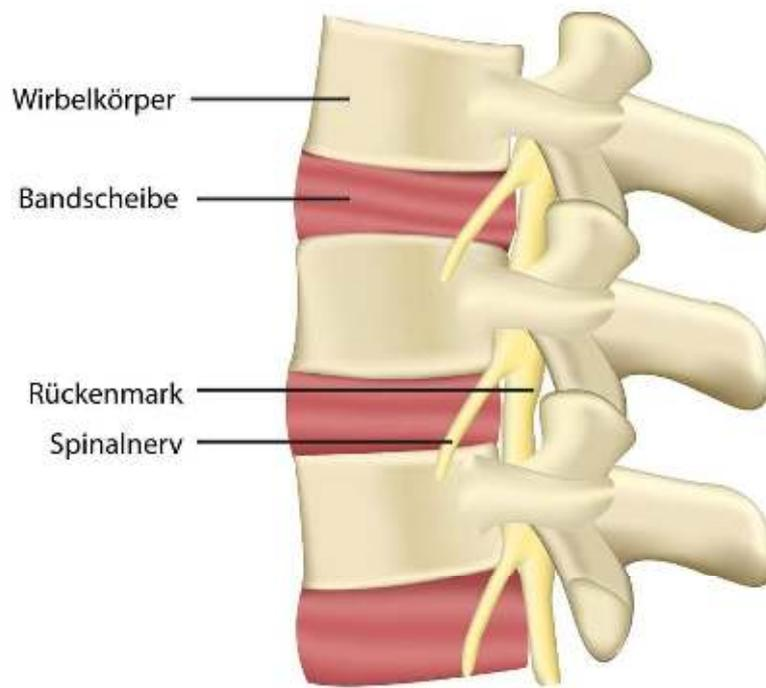

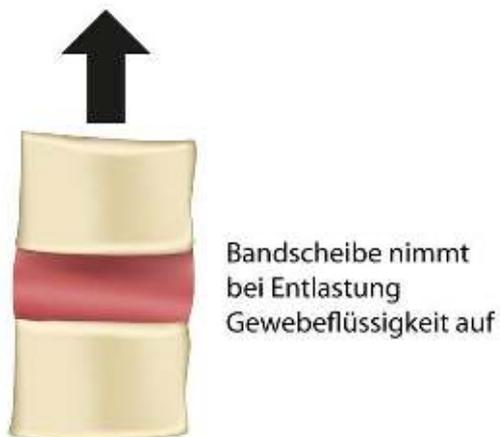

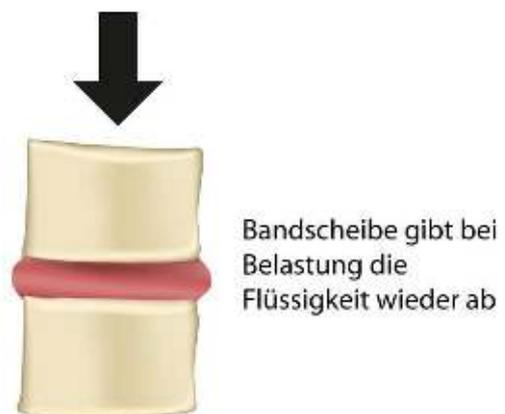

© bilderzweig – Fotolia.com

# Kniegelenk



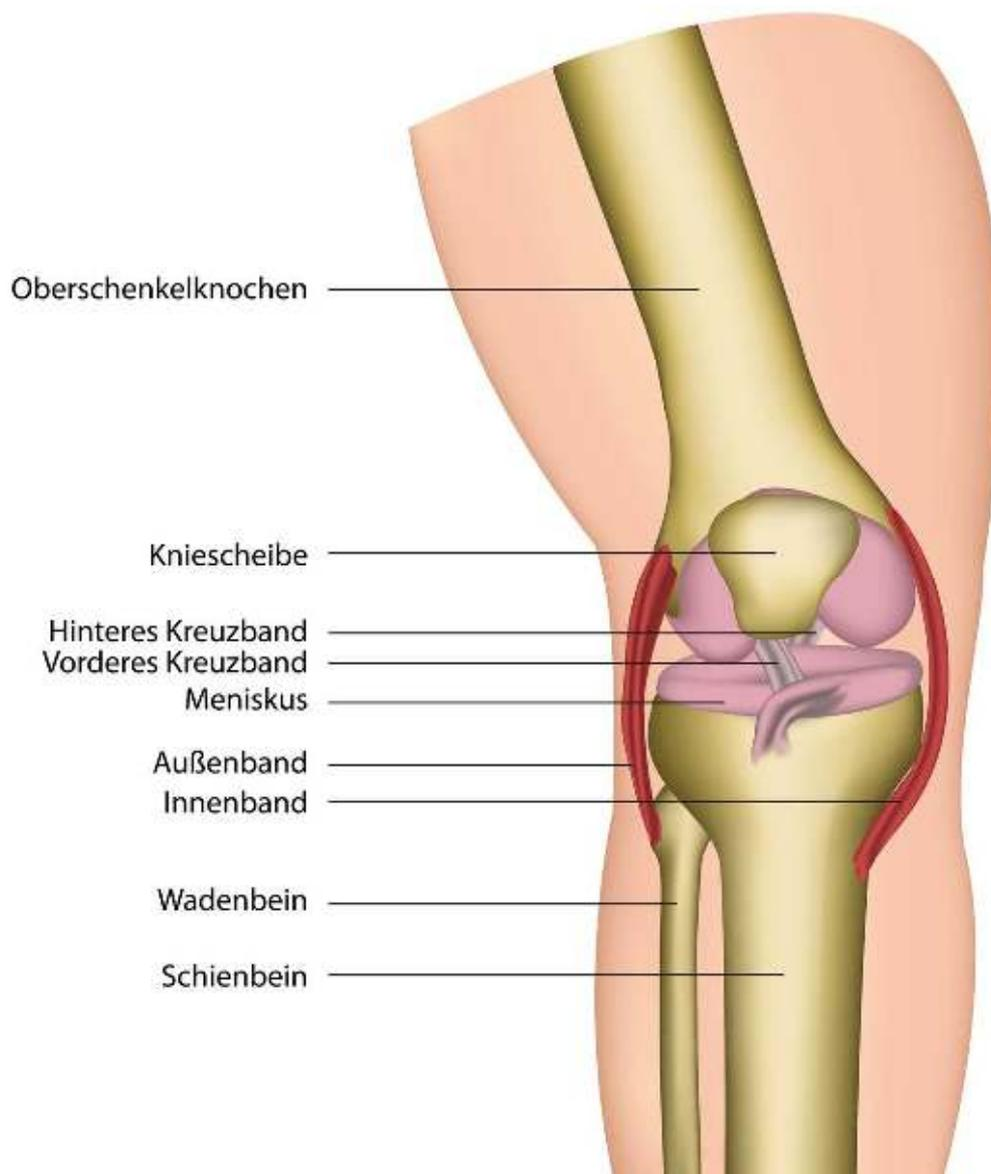

© bilderzweig – Fotolia.com

<http://www.aok-bw.de/orthopaedie>

# Osteoporose



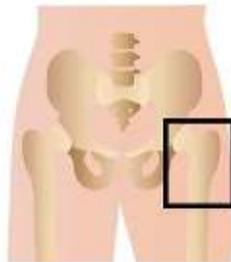

**Osteoporose**  
(Knochenschwund)



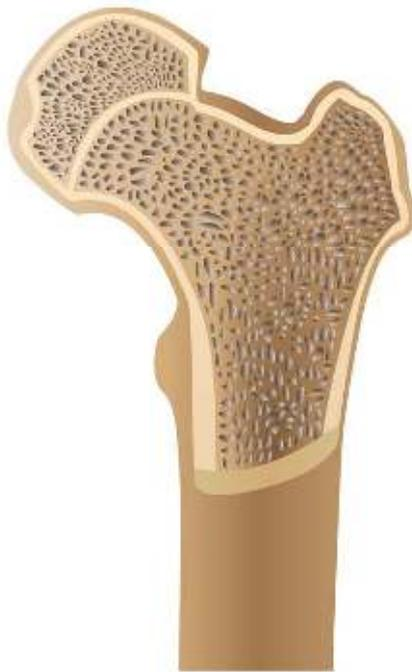

Normaler Knochen

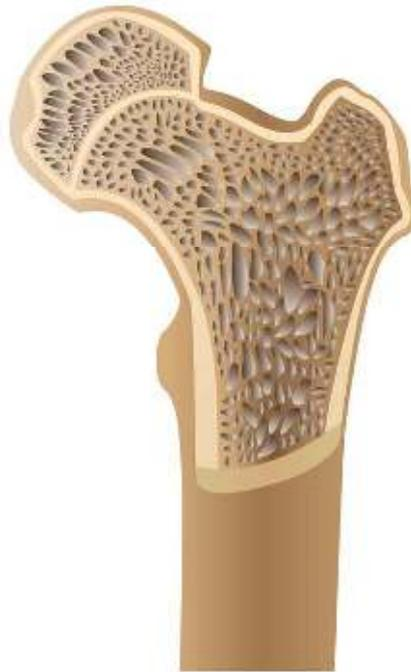

Knochen mit  
Osteoporose

© bilderzweig – Fotolia.com

<http://www.aok-bw.de/orthopaedie>

# Rheumatoide Arthritis



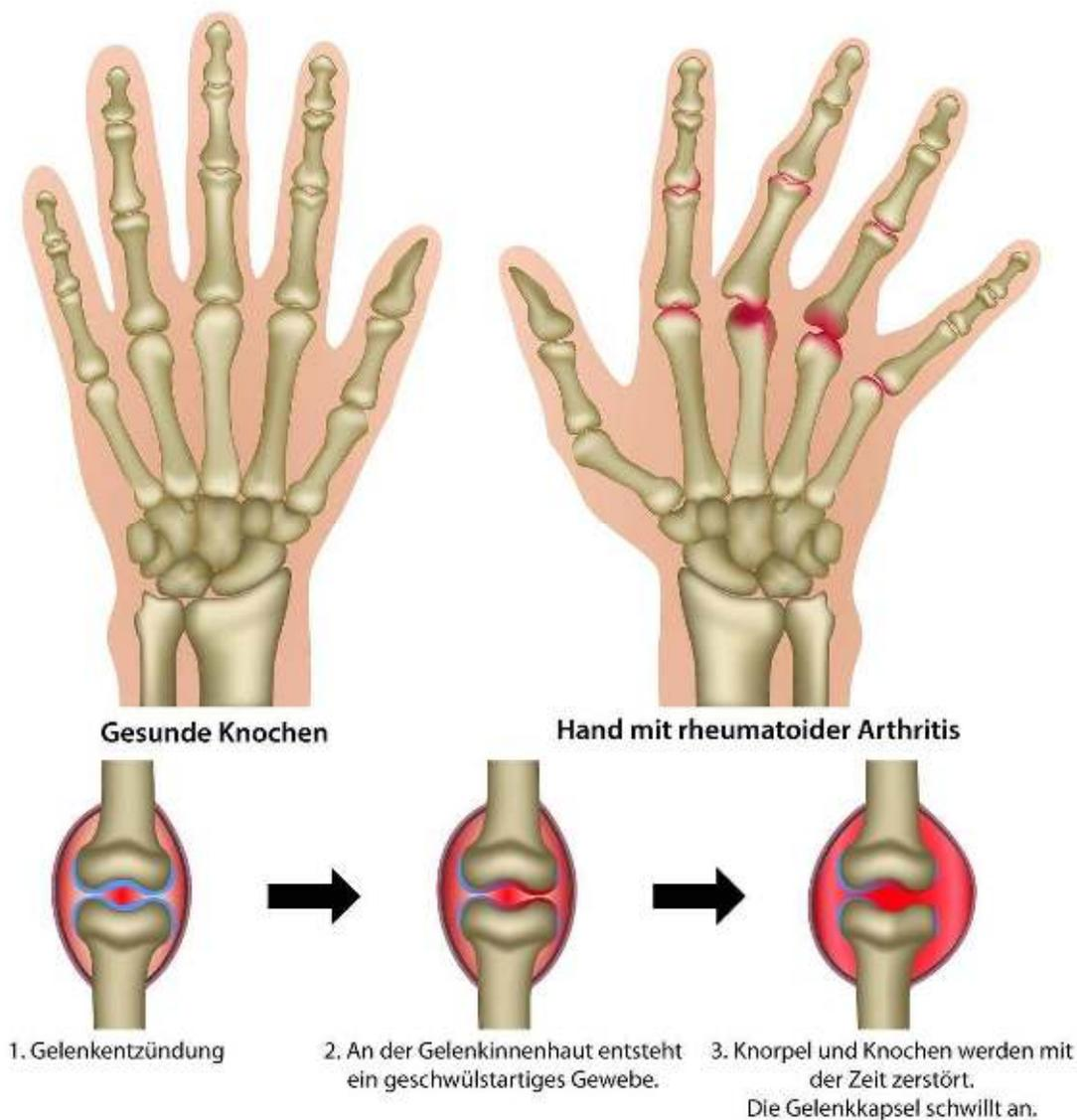

© bilderzweig – Fotolia.com